OCD de l'épaule

radiographier les deux épaules



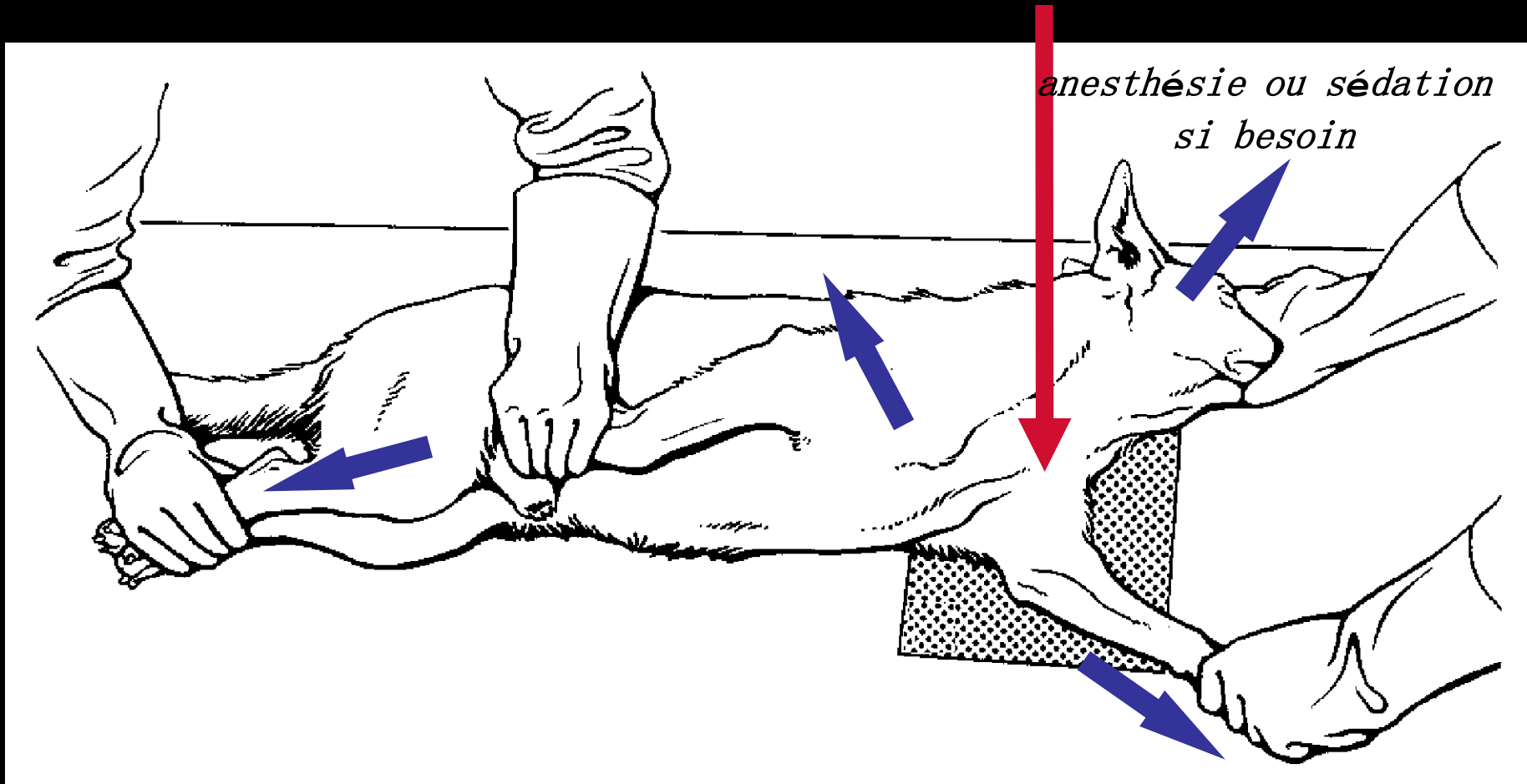

from SCHEBITZ (H.), WILKENS (H.) - Atlas of radiographic anatomy of the dog and cat.

Verlag Paul Parey, Berlin, Hambourg, 1977, 52-54